



PÓLIPO GÁSTRICO GIGANTE:

-- UMA ENTIDADE ENDOSCÓPICA E HISTOLÓGICA RARA --

Martins, C.; Ribeiro, S.; Trabulo, D.; Mangualde, J.; Alves, A.; Gamito, E.; Cremers, I.; Oliveira, A.P.

Centro Hospitalar de Setúbal – Hospital de São Bernardo

- Género masculino
- 70 anos
- Leucodérmico
- Reformado

IDENTIFICAÇÃO

- ADC recto
 - QT + RT neoadjuvante 2008
 - RAR 2009
 - Follow-up em Consulta de Oncologia

CASO CLÍNICO



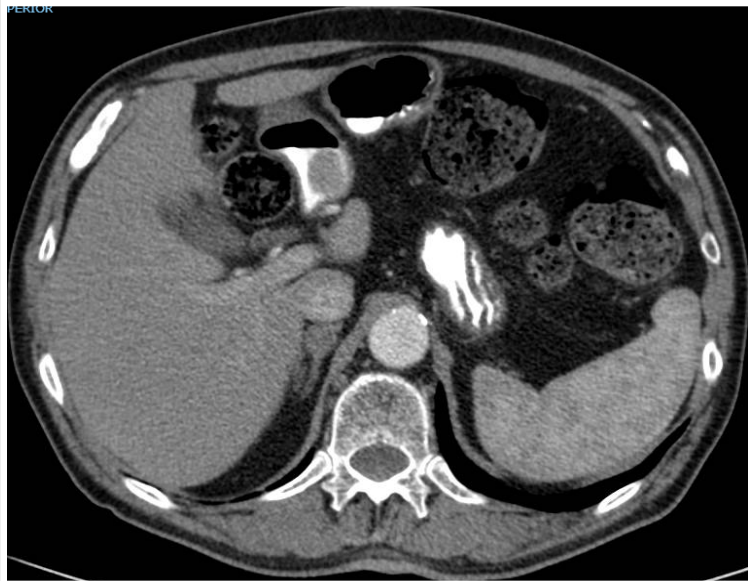

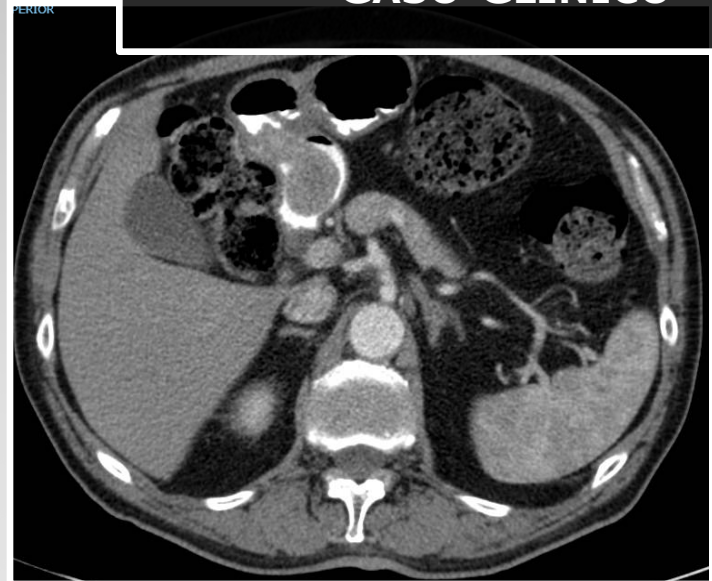

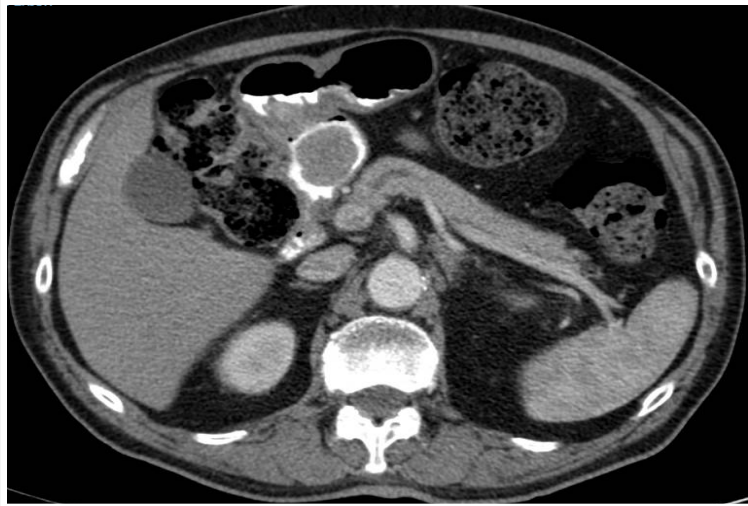

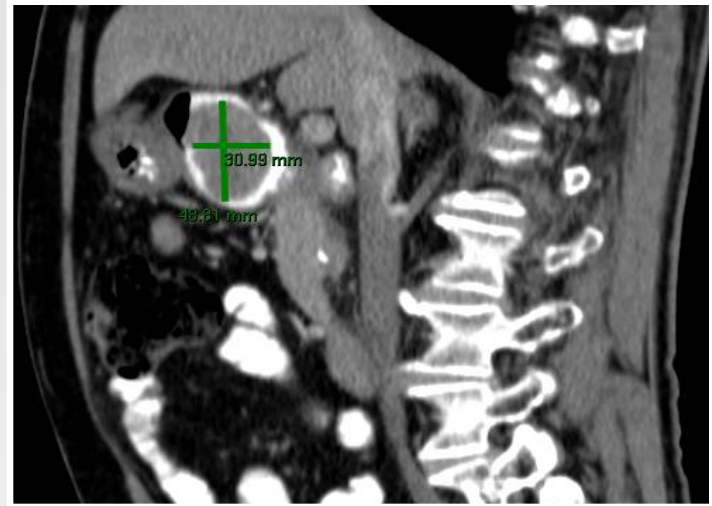

TC AP



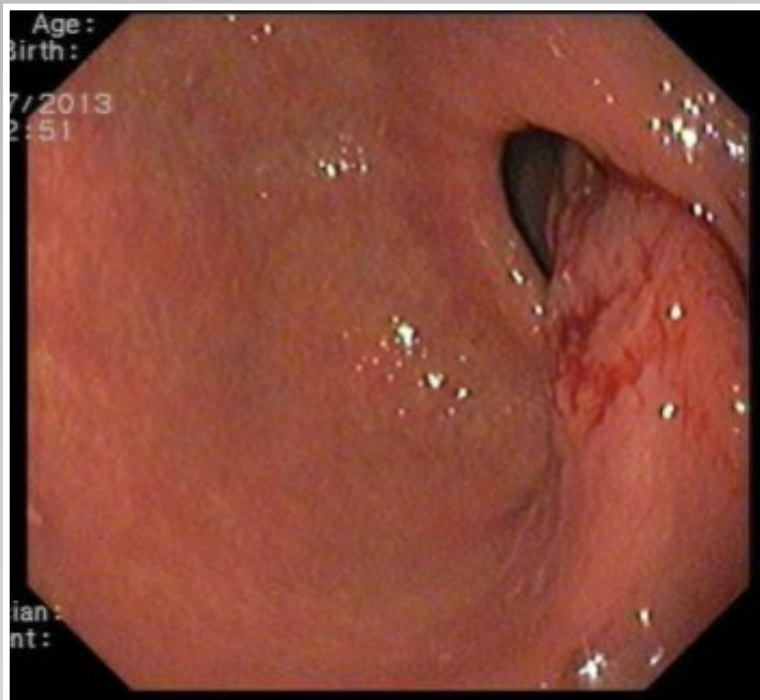

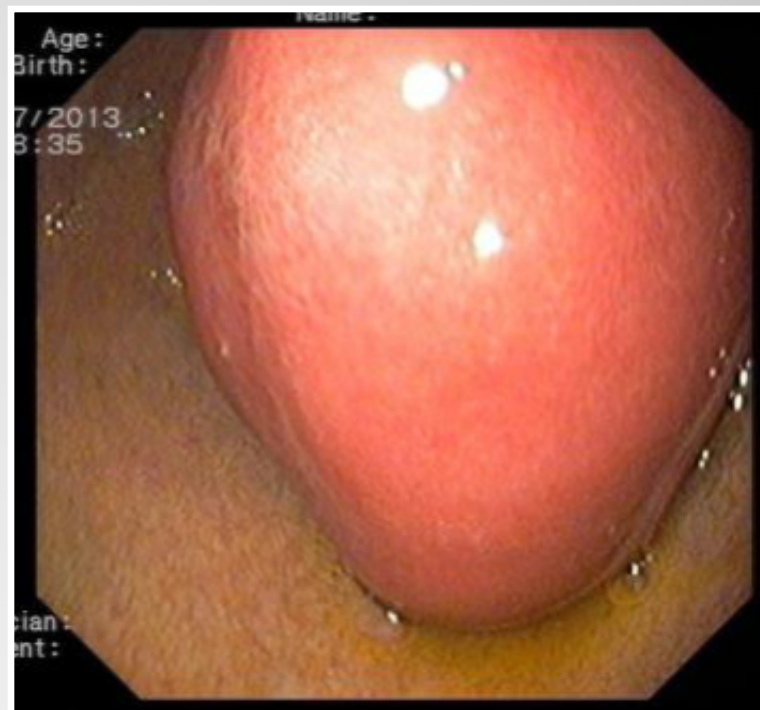

ENDOSCOPIA ALTA DIAGNÓSTICA

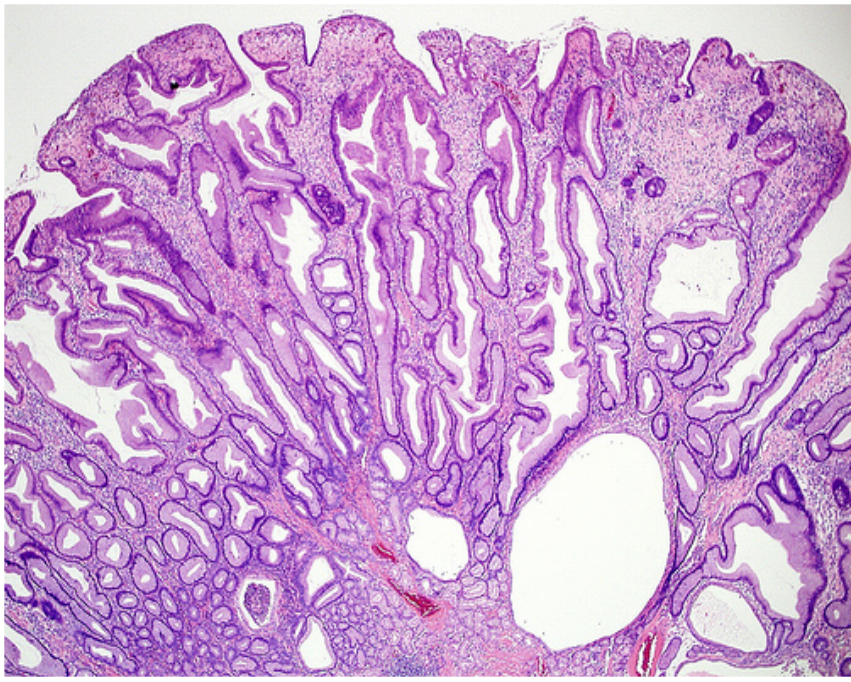

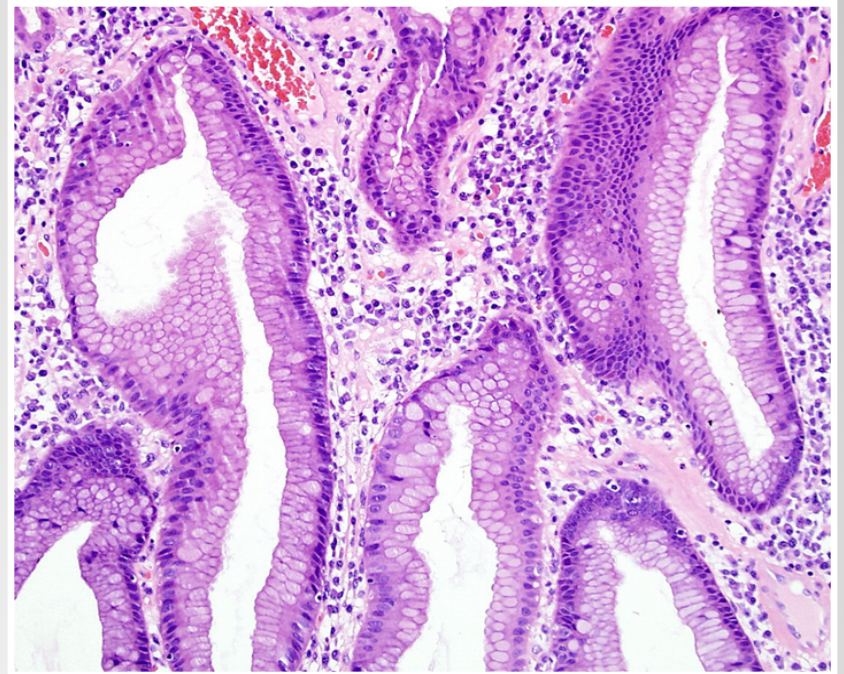

DIAGNÓSTICO HISTOLÓGICO INICIAL

PÓLIPO HIPERPLÁSICO

DIAGNÓSTICO HISTOLÓGICO INICIAL

CASO CLÍNICO



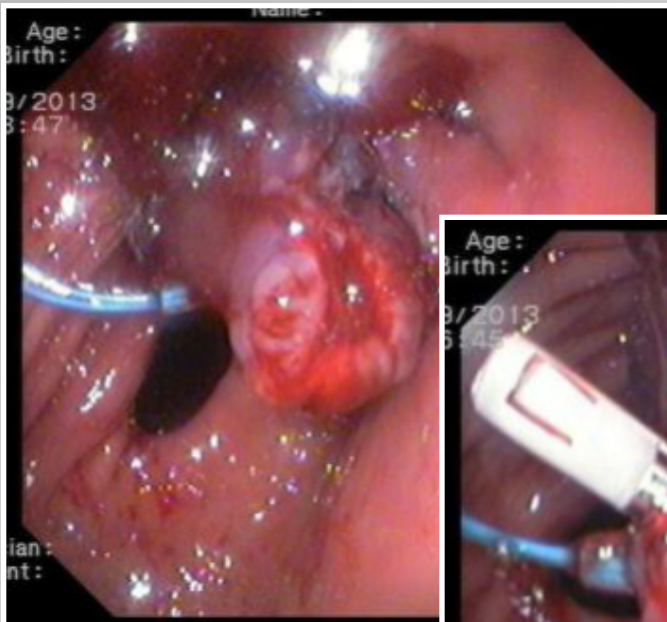

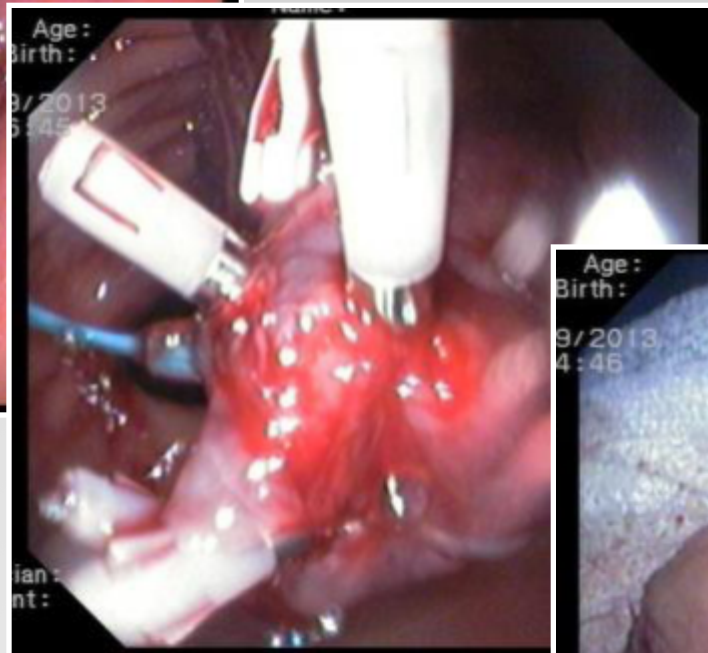

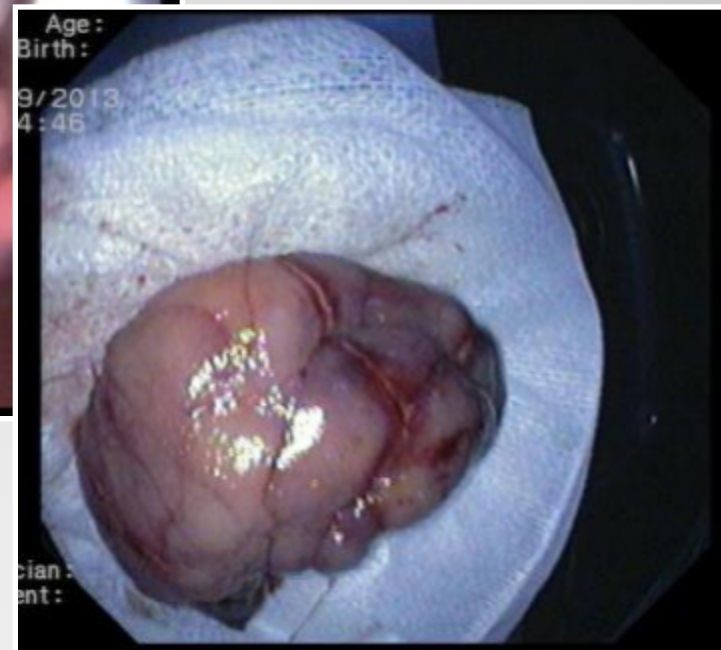

ENDOSCOPIA ALTA TERAPÊUTICA

CASO CLÍNICO

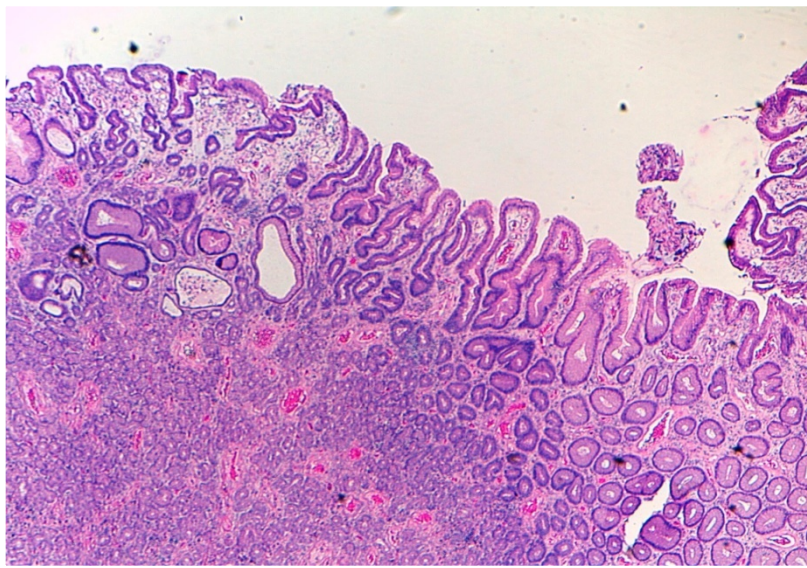

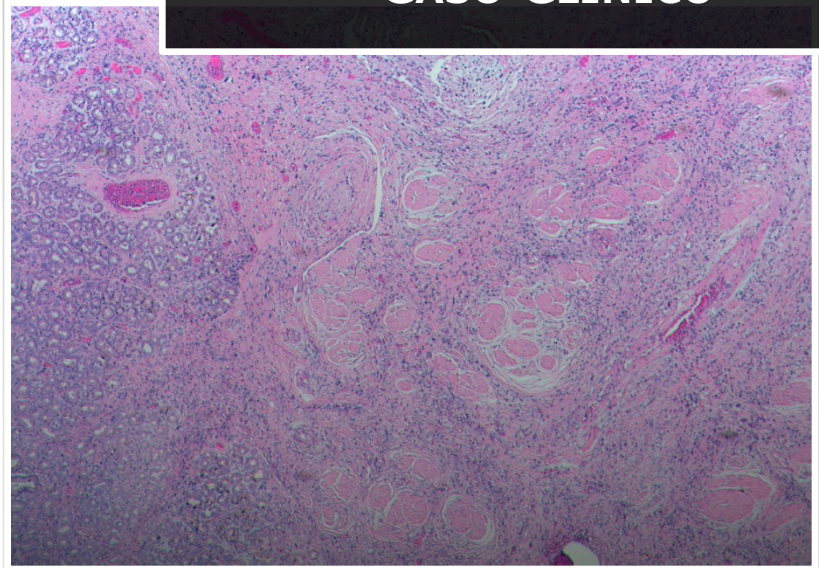

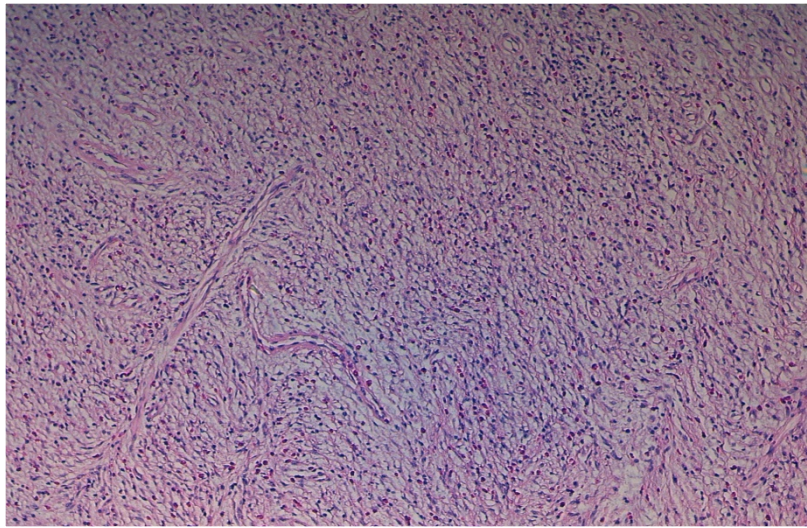

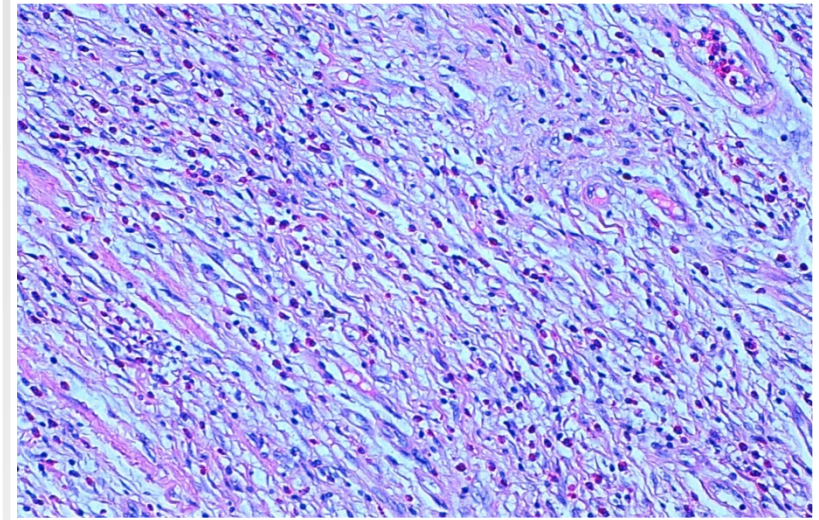

DIAGNÓSTICO HISTOLÓGICO FINAL

CASO CLÍNICO



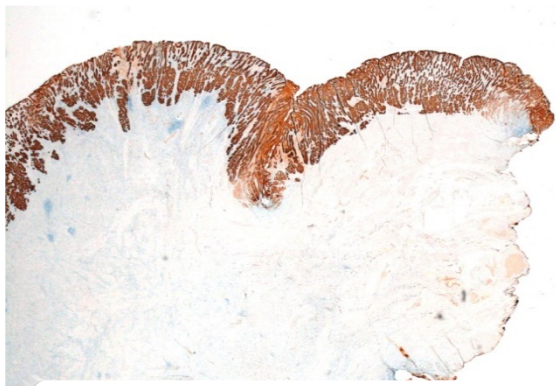

CITOQUERATINAS



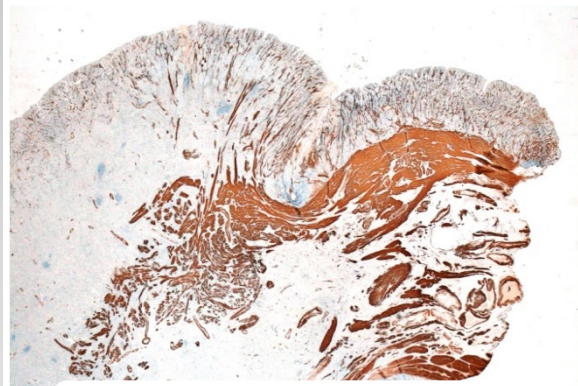

DESMOSINA



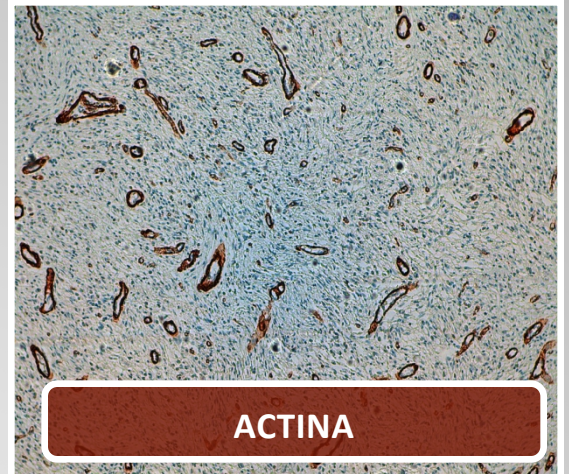

ACTINA



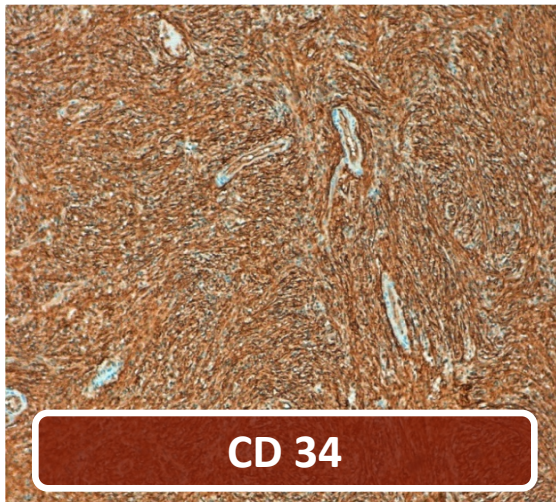

CD 34



CD 117



S 100

DIAGNÓSTICO HISTOLÓGICO FINAL

PÓLIPO FIBRÓIDE INFLAMATÓRIO

DIAGNÓSTICO DEFINITIVO

Epithelial polyps

- ▶ Fundic gland polyp
- ▶ Hyperplastic polyp
- ▶ Adenomatous polyp
- ▶ Hamartomatous polyps
 - Juvenile polyp
 - Peutz—Jeghers' syndrome
 - Cowden's syndrome
- ▶ Polyposis syndromes (non-hamartomatous)
 - Juvenile polyposis
 - Familial adenomatous polyposis

Non-mucosal intramural polyps

- ▶ Gastrointestinal stromal tumour
- ▶ Leiomyoma
- ▶ Inflammatory fibroid polyp
- ▶ Fibroma and fibromyoma
- ▶ Lipoma
- ▶ Ectopic pancreas
- ▶ Neurogenic and vascular tumours
- ▶ Neuroendocrine tumours (carcinoids)

Andrew F Goddard, Rawya Badreldin et al; *"The management of gastric polyps"*; Gut 2010

TIPOS HISTOLÓGICOS DE PÓLIPOS GÁSTRICOS



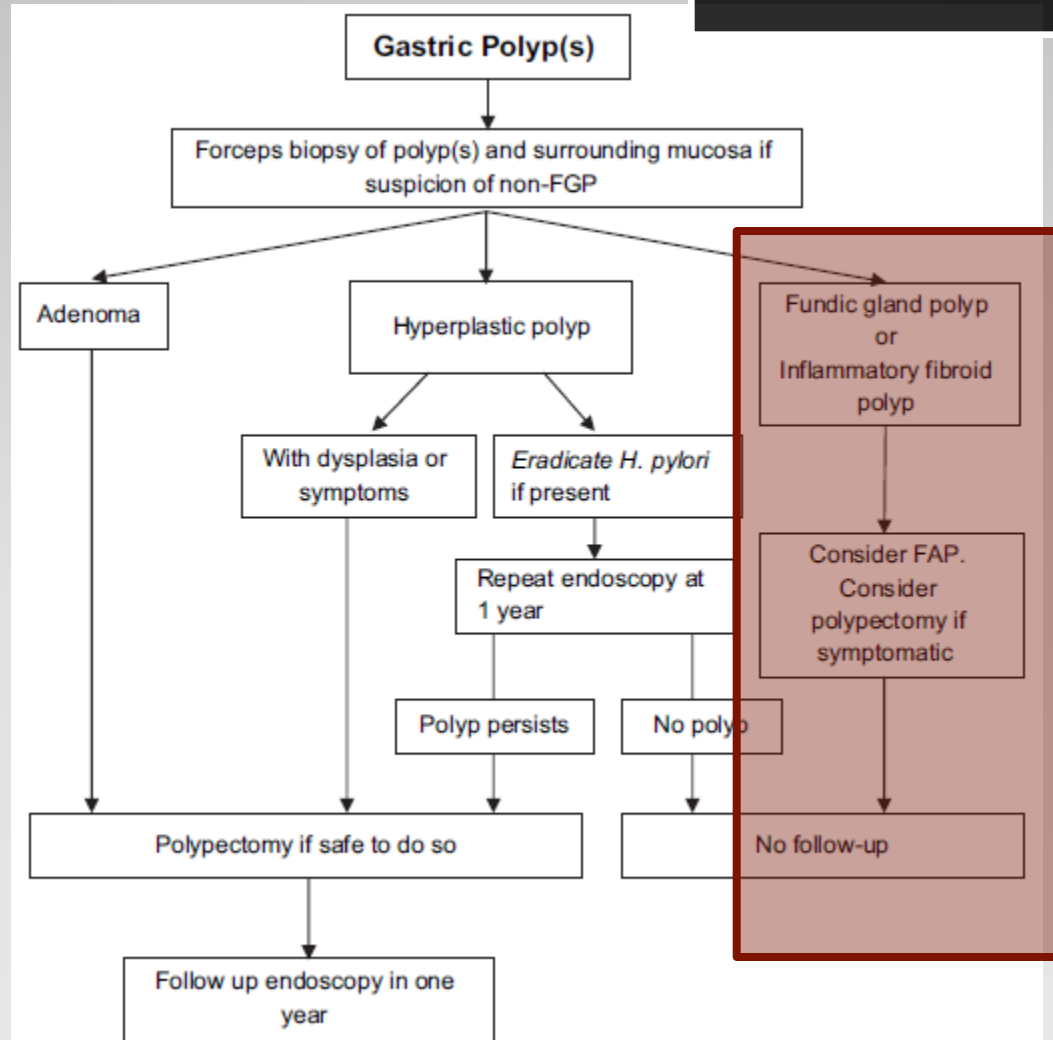

Andrew F Goddard, Rawya Badreldin et al; "The management of gastric polyps"; Gut 2010

ALGORITMO DE ABORDAGEM

- **Goddard AF** et al. *"The management of gastric polyps"*. Gut 2010. 59: 1270-1276;
- **Morais DJ, Yamanaka A, Zeitun JM**, et al. *Gastric polyps: a retrospective analysis of 26,000 digestive endoscopies*. Arq Gastroenterol 2007; 44:14-17;
- **Stolte M, Stich T, Eidt S**, et al. *Frequency, location and age and sex distribution of various types of gastric polyps*. Endoscopy 1994; 26:659-665;
- **Hirasaki S, Matsubara M, Ikeda F**, et al. *Gastric inflammatory fibroid polyp treated with Helicobacter pylori eradication therapy*. Intern Med 2007; 46:855-858;

BIBLIOGRAFIA



OBRIGADO!